

Incomplete Hippocampal Inversion: A Comprehensive MRI Study of Over 2000 Subjects

Claire Cury, Roberto Toro, Fanny Cohen, Clara Fischer, Amel Mhaya, Jorge Samper-González, Dominique Hasboun, Jean-François Mangin, Tobias Banaschewski, Arun L. W. Bokde, et al.

► To cite this version:

Claire Cury, Roberto Toro, Fanny Cohen, Clara Fischer, Amel Mhaya, et al.. Incomplete Hippocampal Inversion: A Comprehensive MRI Study of Over 2000 Subjects. *Frontiers in Neuroanatomy*, Frontiers, 2015, 9, pp.160. 10.3389/fnana.2015.00160 . hal-01251239

HAL Id: hal-01251239

<https://hal.inria.fr/hal-01251239>

Submitted on 5 Jan 2016

HAL is a multi-disciplinary open access archive for the deposit and dissemination of scientific research documents, whether they are published or not. The documents may come from teaching and research institutions in France or abroad, or from public or private research centers.

L'archive ouverte pluridisciplinaire **HAL**, est destinée au dépôt et à la diffusion de documents scientifiques de niveau recherche, publiés ou non, émanant des établissements d'enseignement et de recherche français ou étrangers, des laboratoires publics ou privés.



Distributed under a Creative Commons Attribution| 4.0 International License



Incomplete Hippocampal Inversion: A Comprehensive MRI Study of Over 2000 Subjects

Claire Cury^{1,2,3,4,5,6*}, Roberto Toro^{7,8}, Fanny Cohen^{1,2,3,4,5}, Clara Fischer^{6,9}, Amel Mhaya^{1,2,3,4,5}, Jorge Samper-González^{1,2,3,4,5}, Dominique Hasboun^{1,2,3,4,5,10}, Jean-François Mangin^{6,9}, Tobias Banaschewski¹¹, Arun L. W. Bokde^{12,13}, Uli Bromberg¹⁴, Christian Buechel^{14,15}, Anna Cattrell^{16,17}, Patricia Conrod^{16,18}, Herta Flor¹⁹, Juergen Gallinat^{14,20}, Hugh Garavan¹², Penny Gowland²¹, Andreas Heinz²⁰, Bernd Ittermann²², Hervé Lemaitre²³, Jean-Luc Martinot²³, Frauke Nees¹⁹, Marie-Laure Paillère Martinot^{23,24}, Dimitri P. Orfanos⁹, Tomas Paus^{25,26,27}, Luise Poustka^{11,28}, Michael N. Smolka²⁹, Henrik Walter^{20,30}, Robert Whelan³¹, Vincent Frouin⁹, Gunter Schumann^{16,17}, Joan A. Glaunès³², Olivier Colliot^{1,2,3,4,5,6,10} and The IMAGEN Consortium

OPEN ACCESS

Edited by:

Ricardo Insausti,
University of Castilla-La Mancha, Spain

Reviewed by:

José A. Armengol,
Universidad Pablo de Olavide, Spain
Monica Munoz-Lopez,
University of Castilla-La Mancha,
Spain

*Correspondence:

Claire Cury
claire.cury.pro@gmail.com

Received: 24 July 2015

Accepted: 30 November 2015

Published: 22 December 2015

Citation:

Cury C, Toro R, Cohen F, Fischer C, Mhaya A, Samper-González J, Hasboun D, Mangin J-F, Banaschewski T, Bokde ALW, Bromberg U, Buechel C, Cattrell A, Conrod P, Flor H, Gallinat J, Garavan H, Gowland P, Heinz A, Ittermann B, Lemaitre H, Martinot J-L, Nees F, Paillère Martinot M-L, Orfanos DP, Paus T, Poustka L, Smolka MN, Walter H, Whelan R, Frouin V, Schumann G, Glaunès JA, Colliot O and The IMAGEN Consortium (2015) Incomplete Hippocampal Inversion: A Comprehensive MRI Study of Over 2000 Subjects. *Front. Neuroanat.* 9:160. doi: 10.3389/fnana.2015.00160

¹ Institut national de la santé et de la recherche médicale, U1127, Paris, France, ² Centre National de la Recherche Scientifique, UMR 7225 Institut du Cerveau et de la Moelle épinière, Paris, France, ³ Sorbonne Universités, Université Pierre et Marie Curie Univ Paris 06, UMR S 1127, Paris, France, ⁴ Institut du Cerveau et de la Moelle épinière, Institut du Cerveau et de la Moelle épinière, Paris, France, ⁵ Inria, Aramis Team, Centre de Recherche Paris-Rocquencourt, Paris, France, ⁶ Centre d'Acquisition et de Traitement des Images, Paris, France, ⁷ Centre National de la Recherche Scientifique, Genes, Synapses and Cognition, URA 2182, Institut Pasteur, Paris, France, ⁸ Human Genetics and Cognitive Functions, Institut Pasteur, Paris, France, ⁹ Institut d'Imagerie Biomédicale; Commissariat à l'énergie atomique et aux énergies alternatives; Direction des Sciences du Vivant, Gif-Sur-Yvette, France, ¹⁰ Departments of Neuroradiology and Neurology, AP-HP, Hôpital de la Pitié-Salpêtrière, Paris, France, ¹¹ Department of Child and Adolescent Psychiatry and Psychotherapy, Clinical Faculty Mannheim, Central Institute of Mental Health, University of Heidelberg, Mannheim, Germany, ¹² Discipline of Psychiatry, School of Medicine, Trinity College Dublin, Dublin, Ireland, ¹³ Institute of Neuroscience, Trinity College Dublin, Dublin, Ireland, ¹⁴ Department of Systems Neuroscience, Universitätsklinikum Hamburg Eppendorf, Hamburg, Germany, ¹⁵ Department of Psychology, Stanford University, Stanford, CA, USA, ¹⁶ Institute of Psychiatry, Psychology and Neuroscience, King's College London, London, UK, ¹⁷ MRC Social, Genetic and Developmental Psychiatry Centre, London, UK, ¹⁸ Département de Psychiatrie, Centre Hospitalier Universitaire Sainte-Justine, Université de Montréal, Montréal, QC, Canada, ¹⁹ Department of Cognitive and Clinical Neuroscience, Central Institute of Mental Health, Medical Faculty Mannheim, Heidelberg University, Mannheim, Germany, ²⁰ Department of Psychiatry and Psychotherapy, Campus Charité Mitte, Charité-Universitätsmedizin Berlin, Germany, ²¹ School of Physics and Astronomy, University of Nottingham, Nottingham, UK, ²² Physikalisch-Technische Bundesanstalt, Berlin, Germany, ²³ Institut national de la santé et de la recherche médicale U1000, Neuroimagerie en Psychiatrie, Université Paris-Sud, Université Paris Descartes, Paris, France, ²⁴ AP-HP, Department of Adolescent Psychopathology and Medicine, Maison de Solenn, Cochin Hospital, University Paris Descartes, Sorbonne Paris Cité, Paris, France, ²⁵ Rotman Research Institute, Baycrest, Toronto, ON, Canada, ²⁶ Departments of Psychology and Psychiatry, University of Toronto, Toronto, Canada, ²⁷ Center for Developing Brain, Child Mind Institute, New York, NY, USA, ²⁸ Department of Child and Adolescent Psychiatry, Medical University of Vienna, Vienna, Austria, ²⁹ Department of Psychiatry and Neuroimaging Center, Technische Universität Dresden, Dresden, Germany, ³⁰ Berlin School of Mind and Brain, Humboldt University Berlin, Berlin, Germany, ³¹ Department of Psychology, University College Dublin, Dublin, Ireland, ³² MAP5, Université Paris Descartes, Sorbonne Paris Cité, Paris, France

The incomplete-hippocampal-inversion (IHI), also known as malrotation, is an atypical anatomical pattern of the hippocampus, which has been reported in healthy subjects in different studies. However, extensive characterization of IHI in a large sample has not yet been performed. Furthermore, it is unclear whether IHI are restricted to the medial-temporal lobe or are associated with more extensive anatomical changes. Here, we studied the characteristics of IHI in a community-based sample of 2008 subjects of the IMAGEN database and their association with extra-hippocampal anatomical

variations. The presence of IHI was assessed on T1-weighted anatomical magnetic resonance imaging (MRI) using visual criteria. We assessed the association of IHI with other anatomical changes throughout the brain using automatic morphometry of cortical sulci. We found that IHI were much more frequent in the left hippocampus (left: 17%, right: 6%, χ^2 -test, $p < 10^{-28}$). Compared to subjects without IHI, subjects with IHI displayed morphological changes in several sulci located mainly in the limbic lobe. Our results demonstrate that IHI are a common left-sided phenomenon in normal subjects and that they are associated with morphological changes outside the medial temporal lobe.

Keywords: human hippocampus, malrotation, anatomical variability, brain development, cortical sulci, IMAGEN database, MRI, Large database

INTRODUCTION

The incomplete hippocampal inversion (IHI) is an atypical anatomical pattern of the hippocampus which prominent features are a round, verticalized, and medially positioned hippocampus and a deep collateral sulcus (Baulac et al., 1998; Bernasconi et al., 2005). Different terms have been used to refer to this atypical pattern including “incomplete hippocampal inversion” (Bajic et al., 2008; Raininko and Bajic, 2010), “hippocampal malrotation” (Barsi et al., 2000; Peltier et al., 2005; Gamss et al., 2009), “abnormal hippocampal formation” (Bernasconi et al., 2005), “developmental changes of the hippocampal formation” (Baulac et al., 1998). IHI were mostly described in patients with epilepsy, in particular in patients with malformations of cortical development (MCD) but also in temporal lobe epilepsy (TLE; Lehericy et al., 1995; Baulac et al., 1998; Bernasconi et al., 2005; Bajic et al., 2009), with a prevalence of 30–50%. IHI are not specific of epilepsy and have also been reported in healthy subjects, although with an apparently lower frequency (Bronen and Cheung, 1991; Bernasconi et al., 2005; Bajic et al., 2008). This has led to speculate that IHI may be the end of the phenotypic spectrum of normal hippocampal shape (Bernasconi et al., 2005). IHI are thought to be of developmental origin, as shown by studies in neonates (Righini et al., 2006; Raininko and Bajic, 2010). It is thus tempting to speculate that IHI may be a marker of atypical brain development.

The anatomical pattern of incomplete inversion may be factor of susceptibility to pathological processes. The high prevalence of IHI in patients with epilepsy and MCD has led to think that they may be a marker of abnormal development. Furthermore, IHI have been noted in association with different developmental defects, including agenesis of the corpus callosum (Atlas et al., 1986), and patients with genetic anomalies (Fitoz et al., 2003; Grosso et al., 2003; Andrade et al., 2013; Boronat et al., 2015) that present with increased risk of neuropsychiatric disorders including autism spectrum disorders (Campbell et al., 2006) and schizophrenia (Baker et al., 2011). However, in order to study IHI as a marker of abnormal development in neuropsychiatric diseases, it is important to first fully characterize them in the normal population.

IHI can also challenge the performance of automatic hippocampal segmentation methods, lower segmentation accuracy being found in the presence of IHI (Kim et al., 2012a). While multi-template approaches appear more robust to the

presence of IHI than other types of approaches (Kim et al., 2012b), it remains important to adequately characterize IHI to ensure that volumetry or morphometry studies are not biased by their occurrence.

Until now, IHI in normal subjects remain insufficiently characterized. First, the prevalence of IHI in normal subjects is a matter of debate (Gamss et al., 2009; Raininko and Bajic, 2010). Some authors consider IHI a common finding in healthy subjects (Bajic et al., 2008; Raininko and Bajic, 2010) while other report that they are a rare pattern (Gamss et al., 2009). A possible reason for these discrepancies is that previous studies of IHI in subjects without epilepsy have included a small number of healthy subjects (Bernasconi et al., 2005; Bajic et al., 2008) or have included patients without epileptic seizures but referred for other neurological conditions (Bajic et al., 2008; Gamss et al., 2009), thus leading to an imprecise estimation of their prevalence. Moreover, a probable lateralization of IHI, predominantly in the left hemisphere, has been noted (Baulac et al., 1998; Bernasconi et al., 2005; Raininko and Bajic, 2010). Finally, it is unknown whether this unusual pattern is confined to the medial temporal lobe or is associated with more widespread morphological changes throughout the brain.

Our purpose was to study the prevalence and characteristics of IHI in a large population of normal subjects. We studied a community-based sample of 2008 young subjects of the European database IMAGEN (Schumann et al., 2010). The presence of IHI was assessed visually on 3D T1-weighted magnetic resonance imaging (MRI) data. To that aim, we designed a new visual scale of IHI that includes the most representative published criteria of IHI (Baulac et al., 1998; Bernasconi et al., 2005), includes a reasonable number of items and leads to a robust assessment. In order to explore the association of IHI with extra-hippocampal changes, we performed a morphometric analysis of 45 cortical sulci in each hemisphere, which were extracted using automatic image processing software.

MATERIALS AND METHODS

Participants and MRI Data

We studied a community-based sample of young subjects from the multi-centric European database IMAGEN (Schumann et al., 2010; <http://www.imagen-europe.com/>). Local ethics

TABLE 1 | Characteristics of the studied population.

| Number of subjects | Gender | Age in years mean \pm SD (range) | Handedness (Right/Left/Both) |
|--------------------|--------------|------------------------------------|------------------------------|
| 2008 | 1029 F/978 M | 14.5 \pm 0.4 (12.9–17.2) | 1740/218/14 |

F, Female; M, Male; SD, Standard-Deviation.

committee¹ approved the study. Participants' parents gave informed written consent, and the adolescents gave written assent. We studied 2089 subjects with high-resolution T1-weighted anatomical MRI. For all subjects, T1-weighted MRI were acquired on 3 Tesla scanners (Siemens Verio and TimTrio, Philips Achieva, General Electric Signa Excite, and Signa HDx) using a 3D Magnetization Prepared Rapid Acquisition Gradient Echo (MPRAGE) sequence ($TR = 2300$ ms; $TE = 2.8$ ms, flip angle = 9° ; resolution: $1 \times 1 \times 1$ mm³). We performed quality control of the MRI data, checking for general quality as well as specific visibility of the hippocampal formations. The MRI was judged of sufficient quality for assessment of IHI for 2008 subjects, which were entered into the study (characteristics of the subjects are given in Table 1). In order to perform IHI assessment with a standardized orientation, T1-weighted MRIs were then registered toward the MNI152 atlas using the FSL software using the fully automated affine transformation FLIRT (Jenkinson and Smith, 2001; Jenkinson et al., 2002).

Criteria of Incomplete Hippocampal Inversions

A round and verticalized hippocampus, a deep collateral sulcus, and a medial positioning globally characterize an IHI. For rating IHI, five individual criteria (named C1 to C5) and a global criterion named C0 were defined.

Criterion C1: Verticality and Roundness of the Hippocampal Body

Criterion C1 assesses both the roundness of the hippocampal body and its verticality. Some studies have considered roundness and verticality simultaneously (Lehéricy et al., 1995; Bernasconi et al., 2005), while others have considered them separately (Baulac et al., 1998) or have considered only the roundness (Barsi et al., 2000; Bajic et al., 2008; Gamss et al., 2009; Stiers et al., 2010). In our case, we considered roundness and verticality as a single criterion, in order to limit the number of criteria.

Criterion C1 was evaluated on the first half of the hippocampal body, on coronal slices. The principles used to evaluate this



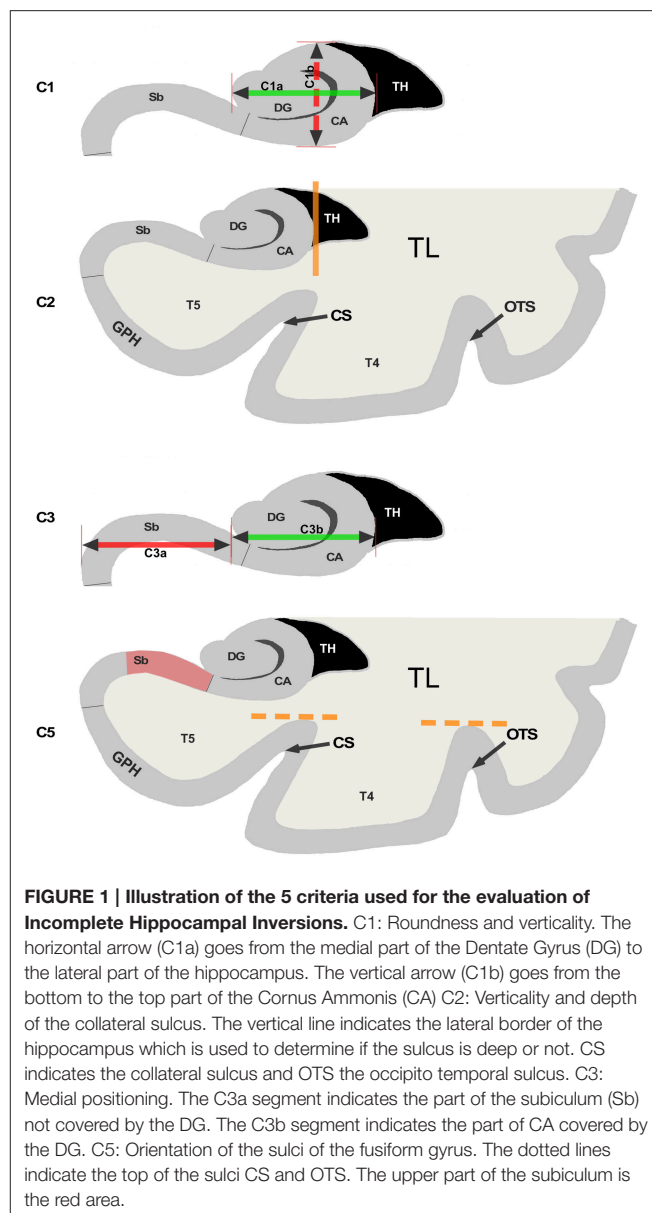

criterion are illustrated on Figure 1C1. Two segments *C1a* and *C1b* are determined. Segment *C1a* represents the width of the hippocampus in a coronal view. It is estimated parallel to the ventral part of the cornu Ammonis (CA)/subiculum and goes from the medial part of the dentate gyrus to the lateral part of CA. The segment *C1b* in a coronal view represents the height of the hippocampal body. *C1b* must be perpendicular to segment *C1a* and goes from the dorsal part of the hippocampus to the ventral part of CA. The roundness is evaluated on three levels: flat (width larger than height, i.e., $C1a > C1b$), round ($C1a = C1b$) or oval ($C1a < C1b$). For the verticality, three levels were used: horizontal if the segment *C1a* is horizontal (with a tolerance of around 10°), oblique if *C1a* is neither horizontal nor vertical (around 45°) and vertical if segment *C1a* is vertical with also a tolerance of around 10° .

¹London: Psychiatry, Nursing and Midwifery (PNM) Research Ethics Subcommittee (RESC), Waterloo Campus, King's College London. Nottingham: University of Nottingham Medical School Ethics Committee. Mannheim: Medizinische Fakultät Mannheim, Ruprecht Karl Universität Heidelberg and Ethik-Kommission II an der Fakultät fuer Klinische Medizin Mannheim. Dresden: Ethikkommission der Medizinischen Fakultät Carl Gustav Carus, TU Dresden Medizinische Fakultät. Hamburg: Ethics board, Hamburg Chamber of Physicians. Paris: CPP IDF VII (Comité de protection des personnes Ile de France), ID RCB: 2007-A00778-45 September 24th 2007. Dublin: TCD School of Psychology REC. Berlin: ethics committee of the Faculty of Psychology. And Mannheim's ethics committee approved the whole study.

Segments on **Figure 1** are here to illustrate and help the new observer to understand the criterion. The evaluation of the MRI is made without tracing such segments.

When roundness and verticality have been determined, they are reported to determine the grade for the C1 criterion following the rules defined in **Table 2**. Examples are shown on **Figure 2**, basically, a flat horizontal hippocampus has a grade $C1 = 0$, a round hippocampus has a grade $C1 = 1$, and a vertical hippocampus has a grade $C1 = 2$.

Criterion C2: Collateral Sulcus

This criterion assesses the verticality and depth of the collateral sulcus relatively to the size of the hippocampus. The collateral sulcus separates the fourth (T4) from the fifth convolution (T5) of the temporal lobe, and supports the collateral eminence. This

criterion is evaluated at the level of the hippocampal body, where the collateral sulcus is easier to identify.

In **Figure 1C2**, the vertical orange line indicates the lateral limit of the hippocampus. The evaluation of this criterion has been defined as follows: if the collateral sulcus (CS) does not cross the lateral limit of the hippocampus, the grade for C2 will be from 0 to 1, i.e., 0, 0.5, or 1. If the CS crosses the lateral limit of the hippocampus, the grade will be from 1 to 2 (i.e., 1, 1.5, or 2). A sulcus can be horizontal, oblique or vertical, a more vertical sulcus will result in a higher grade, as presented in **Table 3**. Examples are given on **Figure 2**.

Criterion C3: Medial Positioning

This criterion assesses the medial positioning of the hippocampus. To evaluate this criterion, we consider the

TABLE 2 | Evaluation of the criterion C1, based on the verticality and roundness of the hippocampal body in a coronal view.

| Roundness/verticality | Horizontal | Oblique | Vertical |
|-----------------------|------------|---------|----------|
| Flat | 0 | 0.5 | NA |
| Round | 0.5 | 1 | 2 |
| Oval | 1 | 1.5 | 2 |

NA, not applicable. Grades are between 0 and 2.

TABLE 3 | Evaluation of the criterion C2, based on the collateral sulcus.

| | CS < H | | CS = H | | CS > H | | |
|-------------|--------|---------|---------|-----|--------|-----|-----|
| Verticality | hor | obl/ver | hor/obl | ver | hor | obl | ver |
| Grade | 0 | 0.5 | 1 | 1.5 | 1 | 1.5 | 2 |

CS, collateral Sulcus; H, Hippocampus; hor, horizontal; obl, oblique; ver, vertical. The depth of the collateral sulcus (CS) is defined by its length compared to the width of the hippocampus (H). The verticality is evaluated on three levels: horizontal (hor) oblique (obl) and vertical (ver). Grades are between 0 and 2.

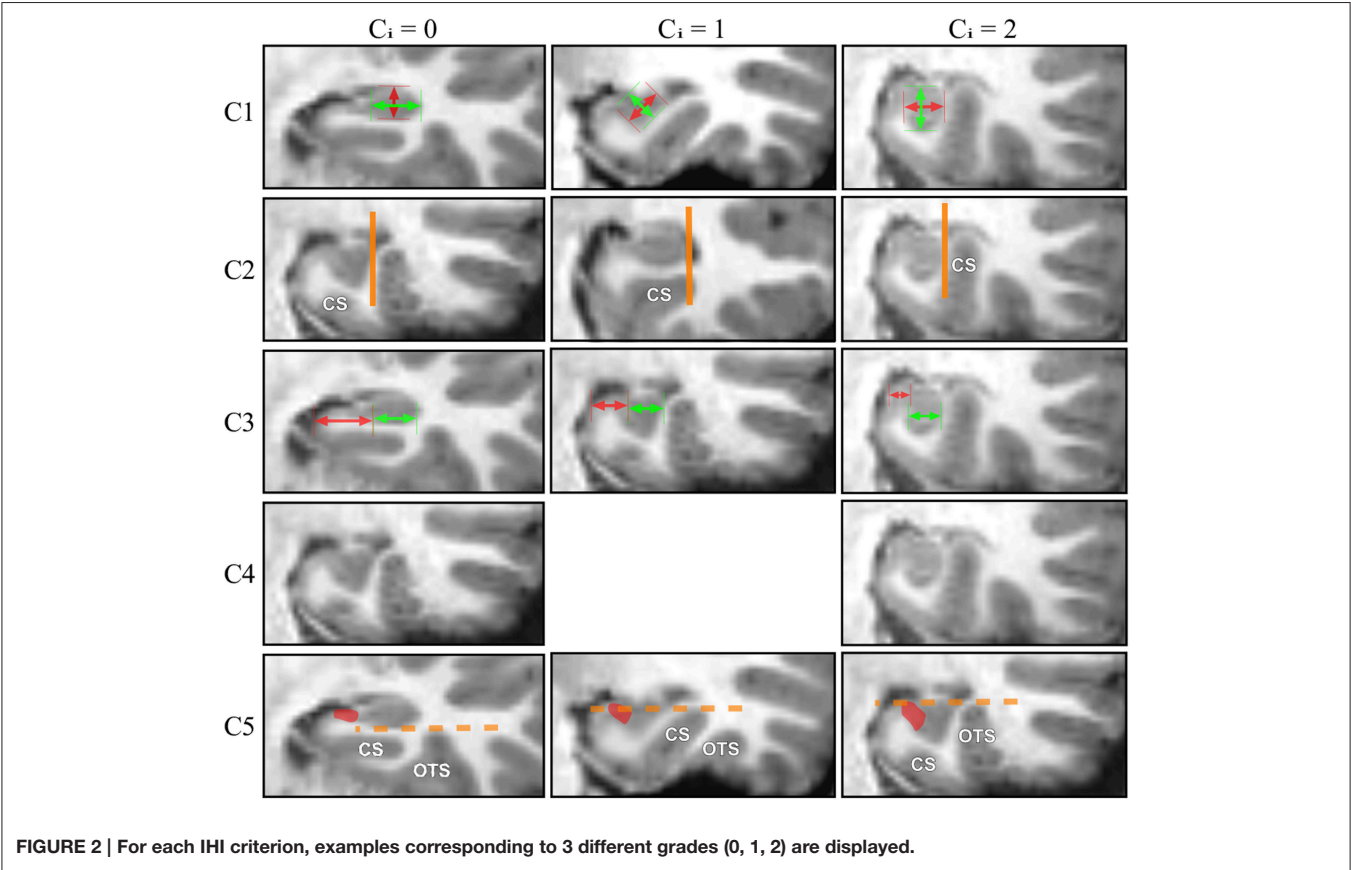

TABLE 4 | Evaluation of the criterion C3, based on the medial positioning of the hippocampus in a coronal view.

| | C3a << C3b | C3a < C3b | C3a = C3b | C3a > C3b | C3a >> C3b |
|------------|------------|-----------|-----------|-----------|------------|
| TH emptied | 2 | 1 | 0.5 | 0 | 0 |
| TH filled | 2 | 1.5 | 1 | 0.5 | 0 |

C3a, Subiculum part not covered by the dentate gyrus; C3b, Cornu Ammonis part covered by the dentate gyrus; TH, Temporal Horn of the lateral ventricle. The medial positioning of the hippocampus is determined by comparing the length of the subiculum part (Sp) not covered by the dentate gyrus to the length of the CA part (CAp) covered by the dentate gyrus. Grades are between 0 and 2.

length of the part of the subiculum that is not covered by the dentate gyrus (segment C3a on **Figure 1C3**) relatively to the ventral part of CA/subiculum that is covered by the dentate gyrus (segment C3b on **Figure 1C3**). Even if the hippocampus is vertical or oblique, segments C3b and C3a are defined orthogonally to the brain midline. In addition, we considered whether the temporal horn (TH) of the lateral ventricle was empty or filled by CSF.

The evaluation is made on five levels: from 0 for a very lateral positioning to 2 for a very medial one. Evaluations are given in **Table 4**. The two extreme grades are without considering the TH: if the C3a segment is not visible because the hippocampus is too close to the ambient cistern, the grade is 2. Similarly, if the subiculum is very long compared to the C3b part, the grade is 0, regardless of the TH. In other situations, the grade is modulated by the configuration of the TH, as presented in **Table 4**. Examples are displayed on **Figure 2**.

Criterion C4: Subiculum

This criterion assesses the thickness of the subiculum, as in Bernasconi et al. (2005). The subiculum is considered as abnormal if it is bulging upward, therefore looking thickened, which corresponds to a grade equal to 2. Otherwise, the subiculum is considered normal and the grade is 0.

Criterion C5: Sulci of the Fusiform Gyrus (T4)

This is a new criterion, which complements criterion C2. Indeed, we observed that IHI are not only associated with atypical patterns of the collateral sulcus (CS) but also of the occipito-temporal sulcus (OTS) which separates the fourth temporal (T4) and the third temporal (T3) convolutions. In that case, the OTS is deep and comes laterally to the hippocampus. Criterion C5 takes into account both the CS and the OTS. We evaluate if one of these sulci is deep enough to cross the level of the subiculum. In **Figure 1C5**, we can see that none of the two sulci, which superior parts are indicated by dotted lines, goes over the subiculum indicated by the red area.

The evaluation is made on three levels. If none of the sulci exceed the level of the subiculum, the grade is 0. If one of the sulci crosses sideways the level of the subiculum, with an oblique orientation, the grade is 1; if a sulcus exceeds vertically the subiculum, the grade is 2. Examples are displayed on **Figure 2**.

Criterion C0: Global Aspect of the Hippocampus

In addition to these five individual criteria, we also defined a global criterion indicating the presence of an IHI. This was done in order to provide a global assessment of the presence of an IHI. Criterion C0 is evaluated on three levels, a grade of 0 is given if the hippocampus has a common aspect, a grade of 2 is given if the hippocampus has a pronounced incomplete inversion which corresponds to the total IHI in the literature (Baulac et al., 1998; Bajic et al., 2008), and a 1 is given if the hippocampus does not have a common aspect (flat and horizontal) neither a clear incomplete inversion, which corresponds to a partial IHI (Bajic et al., 2008).

Assessment of Incomplete Hippocampal Inversions

IHI were assessed by two trained observers (CC and FC). Forty-two subjects were randomly selected to evaluate the intra- and inter-observer reproducibility of the evaluations. Half of the remaining 1966 subjects were evaluated by CC; the other half was evaluated by FC. Additionally CC checked the evaluations given by FC, and FC checked the evaluations given by CC in order to homogenize evaluations.

Intra- and Inter-Observer Reproducibility

To evaluate the reproducibility, each observer (CC and FC) evaluated twice the same series of 42 subjects. The first time was after the evaluation of 200 subjects, and the second time after assessment of 900 subjects, with at least 3 weeks in between. Intra- and inter-observer reproducibility were computed using kappa tests (Viera and Garrett, 2005) for the criteria C0, C4, and C5, and a weighted kappa tests for criteria C1, C2, and C3. Reproducibility of criterion C4 could not be evaluated because all subjects used for reproducibility assessment had a C4 grade equal to zero.

Sulcal Morphometry

For each subject, cortical sulci were automatically extracted and identified from T1-weighted MRI using the Morphologist toolbox (Fischer et al., 2012) of the BrainVisa software (<http://brainvisa.info>). Briefly, this method involves the following steps: (1) brain extraction and separation of hemispheres; (2) classification of white matter (WM), gray matter (GM), and cerebro-spinal fluid (CSF); (3) reconstruction of the surfaces corresponding to the GM-WM and GM-CSF interface maps; (4) extraction of the sulcal folds by segmenting the skeletonized GM/CSF interface; (5) automatic labeling of individual cortical sulci using a machine learning approach. We analyzed 45 cortical sulci per hemisphere. These sulci are listed on **Figure 3**.

In all subjects, the output of the automatic procedure was quality controlled by a trained observer (CF) using a standardized procedure to identify possible labeling errors. Labeling quality was judged sufficient in 1705 cases that were retained for the sulcal morphometry analysis. For each identified sulcus, we computed the following morphological measures: surface of the sulcus medial sheet, maximal and mean depth along the sulcus,

(χ^2 test, $\chi^2 = 129.2$, $DF = 2$, $p < 10^{-28}$). **Table 7** displays the co-occurrences of left and right IHI. One can note that the majority of right IHI are in fact bilateral IHI, unilateral right IHI having low frequency. On the other hand, unilateral left IHI are common.

The frequencies did not differ between males and females for criterion C0 ($\chi^2 = 4.41$, $DF = 2$, $p = 0.11$ for left; $\chi^2 = 1.29$, $DF = 2$, $p = 0.52$ for right). The frequencies also did not depend on handedness ($\chi^2 = 2.29$, $DF = 2$, $p = 0.89$ for left; $\chi^2 = 5.07$, $DF = 2$, $p = 0.54$ for right).

For all individual criteria, the repartition was statistically different between left and right (**Table 8**). The sum of grades for all individual criteria (C1 to C5) provides an overall degree of IHI between 0 and 10, denoted as IHI score. **Figure 4** shows the repartition of IHI score with respect to the grade of the

global criterion C0. We can note that the populations with Total IHI and without IHI are well separated. On the other hand, the intermediate class of “Partial IHI” overlaps with the two others. This highlights the consistency between the global criterion C0 and the individual criteria C1 to C5.

Furthermore, we computed the optimal threshold grade on IHI score to classify a given hippocampus into IHI or not, using the global criterion C0 as a reference. To compute this threshold, we used only hippocampi with a C0 grade of 0 (absence of IHI) or 2 (Total IHI). We then computed the threshold on IHI score that maximizes the accuracy of the classification between cases with and without IHI. The optimal threshold is 3.75, i.e., hippocampi without IHI correspond to IHI score < 4 , and hippocampi with IHI correspond to IHI score ≥ 4 . **Table 9** reports the frequencies of IHI using this threshold, it indicates both frequencies obtained without taking into account the hippocampi with C0 = 1 (which are thus very close to those reported in **Table 6**) and frequencies obtained when classifying all hippocampi.

TABLE 6 | Frequency (in % of each side) of IHI, according to the global criterion C0, for left and right hippocampi.

| C0 | No IHI | Partial IHI | IHI |
|-------|-----------------------------|-----------------------------|-----------------------------|
| Left | 70.9% CI: [68.9%; 72.9%] | 11.9% CI: [10.5%; 13.3%] | 17.1% CI: [15.5%; 18.7%] |
| Right | 84.6% CI: [83.0%; 86.2%] | 9.0% CI: [7.7%; 10.3%] | 6.5% CI: [5.4%; 7.6%] |

CI, Confidence Interval at 95%.

TABLE 7 | Co-occurrences (in % of the population) of IHI for the left and right hippocampi, according to the global criterion C0.

| Left vs. Right | No IHI Right | Partial IHI Right | IHI Right |
|------------------|-----------------------------|--------------------------|--------------------------|
| No IHI Left | 65.9% CI: [63.8%; 68.0%] | 3.1% CI: [2.3%; 3.9%] | 1.9% CI: [1.3%; 2.5%] |
| Partial IHI Left | 7.9% CI: [6.7%; 9.1%] | 3.5% CI: [2.7%; 4.3%] | 0.5% CI: [0.2%; 0.8%] |
| IHI Left | 10.8% CI: [9.4%; 12.2%] | 2.3% CI: [1.6%; 3.0%] | 4.0% CI: [3.1%; 4.9%] |

CI, Confidence Interval at 95%.

TABLE 8 | Repartition of grades for each individual criterion (in % of each criteria Ci).

| | Left | | | | | Right | | | | | p-value |
|----|------|-----|-----|-----|-----|-------|-----|-----|-----|----|----------------|
| | 0 | 0.5 | 1 | 0.5 | 2 | 0 | 0.5 | 1 | 1.5 | 2 | |
| C1 | 23% | 44% | 23% | 8% | 1% | 20% | 28% | 18% | 3% | 0% | $p < 10^{-26}$ |
| C2 | 18% | 42% | 28% | 11% | 1% | 9% | 57% | 29% | 4% | 0% | $p < 10^{-81}$ |
| C3 | 27% | 40% | 21% | 10% | 2% | 38% | 39% | 17% | 5% | 1% | $p < 10^{-20}$ |
| C4 | 97% | NA | NA | NA | 3% | 98% | NA | NA | NA | 2% | $p < 10^{-4}$ |
| C5 | 59% | NA | 20% | NA | 20% | 85% | NA | 6% | NA | 9% | $p < 10^{-73}$ |

NA, Not Applicable. We tested whether the repartition differs between left and right for each criterion (χ^2 test).

Sulcal Morphometry

Sulci extraction was considered of sufficient quality for 1705 subjects. To ensure that restriction to this subpopulation did not bias the results, we computed IHI frequencies in these 1705 subjects. For left hippocampi, 383 were part of the IHI group and 1265 of the non-IHI group. For right hippocampi, 134 were part of the IHI group and 1265 of the non-IHI group. These proportions are similar to those of the whole population (presented in **Table 9**, second and fourth columns).

Sulcal characteristics that were significantly different between the two groups are reported in **Table 10** and displayed on **Figure 5**. Differences in left side were ipsilateral to the IHI, and in both sides for the right side.

DISCUSSION

In this paper, we characterized IHIs and studied their prevalence in a large population of young normal subjects. We demonstrated that IHI are a common anatomical pattern in normal subjects, that they are much more frequent in the left hemisphere and that they are associated to more widespread morphological changes outside the hippocampus.

The existence of IHI in normal subjects was already known (Bernasconi et al., 2005; Bajic et al., 2009; Gamss et al., 2009) but

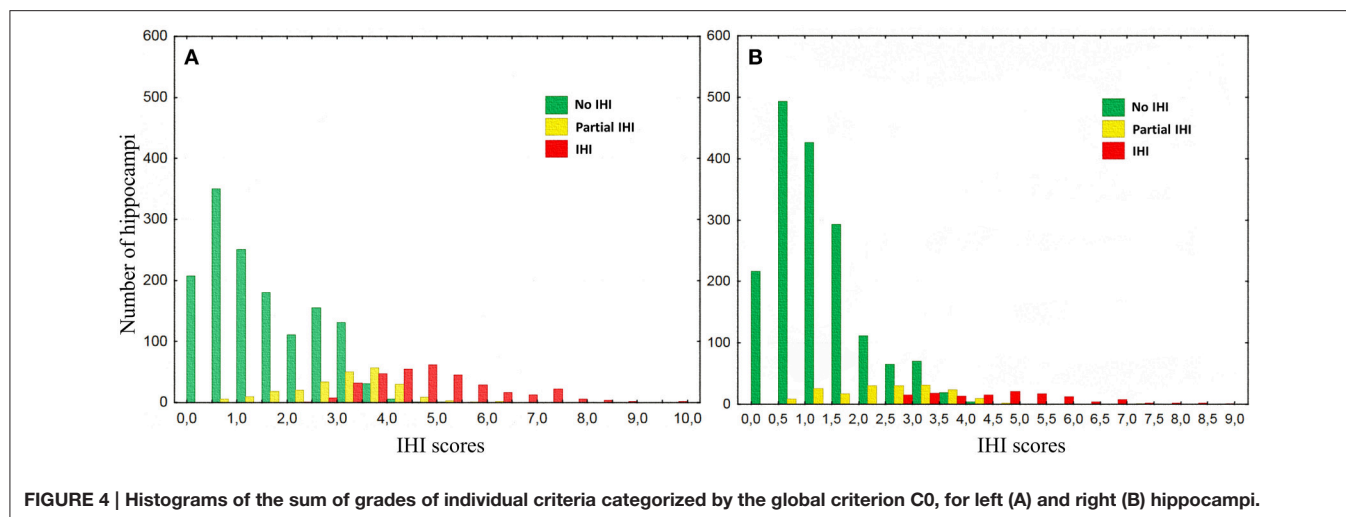

TABLE 9 | Frequency (in % of the whole population for each side) of IHI using the threshold IHI score <4.

| | Left hippocampi | | Right hippocampi | |
|--------|------------------------|----------------------------|------------------------|----------------------------|
| | Fixing the partial IHI | Classifying all hippocampi | Fixing the partial IHI | Classifying all hippocampi |
| IHI | 17% | 22% | 6% | 8% |
| No IHI | 71% | 78% | 85% | 92% |

By fixing the partial IHI group (i.e., we ignore this group for the classification), or by classifying the whole population.

their prevalence was a matter of debate, some authors arguing that IHI are a rare finding in patients without epilepsy (Gamss et al., 2009) and others reporting that IHI are a common variant (Bajic et al., 2009; Raininko and Bajic, 2010). The discrepancies between previous studies can be due to: (1) relatively small number of subjects resulting in imprecise estimates of the frequency; (2) populations that mixed healthy controls and patients without epilepsy but with other neurological conditions; (3) different sets of criteria for assessing IHI. Our study relied on a large population of normal subjects, providing reliable estimates with narrow confidence intervals. Furthermore, we included only young normal subjects thus avoiding the occurrence of medical conditions that could bias the estimates or of age-related morphological changes that could make the visual evaluation difficult.

Incomplete inversions were clearly more frequent in the left than in the right hemisphere. Furthermore, unilateral right IHI were particularly rare. This finding is consistent with previous studies (Barsi et al., 2000; Bajic et al., 2009; Raininko and Bajic, 2010). It seems that an asymmetric development of the hippocampus is common, and that this asymmetry is lateralized, the right hippocampus developing at faster pace in a vast majority of cases (Bajic et al., 2012). This implies that the hippocampal inversion as well as the closing of the hippocampal sulcus may occur earlier in the right hemisphere. One can thus think that, if

the hippocampal inversion process is stopped at a specific time, it may be incomplete only in the left hemisphere. Furthermore, in normal adults, various studies have shown asymmetry in hippocampal volumes, the right being larger (Pedraza et al., 2004; Lucarelli et al., 2013). Whether this volumetric asymmetry could be related to increased prevalence of IHI in the left hippocampus remains to be studied. Furthermore, there are also functional differences between the two hippocampi: the right is predominantly involved in memory for locations within an environment whereas the left hippocampus plays a central role in context-dependant episodic memory or in autobiographical memory (Bohbot et al., 1998; Maguire, 2001; Burgess, 2002). Asymmetry of gene expression levels has been demonstrated in the hippocampi of rats (Moskal et al., 2006) as well as the human cerebral cortex (Sun et al., 2005), which could in turn provide a basis of structural and functional asymmetries.

Compared to subjects without IHI, subjects with IHI had different morphological characteristics in several cortical sulci. This demonstrates that morphological changes associated with IHI are not confined to the hippocampus or to the medial temporal lobe. In left IHI, sulcal changes were located on the internal part of the cortex (Figure 5), and followed the limbic lobe which is involved in memories formation, long term memory and emotions, and includes the hippocampus (Duvernoy, 2005). In right IHI, differences were less extensive and confined to the collateral sulcus and the central sulcus of the right hemisphere. For the right IHI we also found differences in the left hemisphere, however right IHI are mainly bilateral; indeed in Table 10, the results for the calcarine fissure are very similar for left IHI vs. left hemisphere and right IHI vs. left hemisphere. Therefore, we cannot say that right IHI are related with morphological changes in the left hemisphere.

The hippocampal formation is the first cortical area to differentiate (Humphrey, 1967) and at 30 gestational weeks (GW), the hippocampus formation has acquired most of the features observed in the adult population. Primordial hippocampi seem to be observable from 7 GW (Baker and Barkovich, 1992). At 10 GW, the dentate gyrus and the cornu

TABLE 10 | Results of association between IHI scores and sulci measurements.

| | Sulci | Measure | Mean of IHI group | Mean of no-IHI group | Cohen's d | T | Corrected p-value |
|---|--|--------------|-------------------|----------------------|-----------|-------|-------------------|
| Left Hippocampi vs. Left Hemisphere | Calcarine fissure (F.Cal.) | GM thickness | 3.7875 | 3.8853 | −0.33 | −5.72 | 1.13e-05 |
| | | Opening | 1.8468 | 1.5848 | 0.5 | 9.72 | 8.79e-19 |
| | | Surface | 2127.1 | 2362.0 | −0.36 | −5.89 | 4.11e-06 |
| | Collateral sulcus (F.Coll.) | Max depth | 26.560 | 21.384 | 0.36 | 7.19 | 8.52e-10 |
| | | Opening | 1.6391 | 1.5341 | 0.29 | 5.13 | 2.9e-04 |
| | Callosal sulcus (S.Call.) | Max depth | 11.263 | 12.520 | −0.38 | −6.41 | 1.63e-07 |
| | | Mean depth | 6.7289 | 7.2136 | −0.45 | −7.7 | 2.10e-11 |
| | | Length | 100.59 | 111.48 | −0.31 | −5.5 | 4.02e-05 |
| | | Opening | 4.1009 | 3.5540 | 0.38 | 6.9 | 6.32e-09 |
| | | Surface | 932.01 | 1113.0 | −0.42 | −7.28 | 4.65e-10 |
| | Lingual sulcus (S.Li.) | Mean depth | 10.014 | 9.5270 | 0.24 | 4.37 | 1.17e-02 |
| | Occipito-temporal sulcus (S.O.T.lat.ant) | Opening | 3.1394 | 2.8511 | 0.22 | 4.12 | 3.62e-02 |
| Right Hipp vs. Right Hem | Collateral sulcus (F.Coll.) | Max depth | 26.205 | 21.436 | 0.35 | 5.05 | 4.61e-04 |
| | Central sulcus (S.C.) | GM thickness | 3.6417 | 3.7501 | −0.32 | −4.08 | 4.25e-02 |
| Right Hipp vs. Left Hem | Calcarine fissure (F.Cal.) | Opening | 1.8009 | 1.5848 | 0.46 | 5.72 | 1.17e-05 |

GM, gray matter; Hipp, Hippocampi; Hem, Hemisphere; T, T Statistic of the t-test; d, effect size. The table lists the sulci for which a significant difference between the two groups was found (statistical threshold was $p < 0.05$ corrected for multiple comparisons using Bonferroni correction).



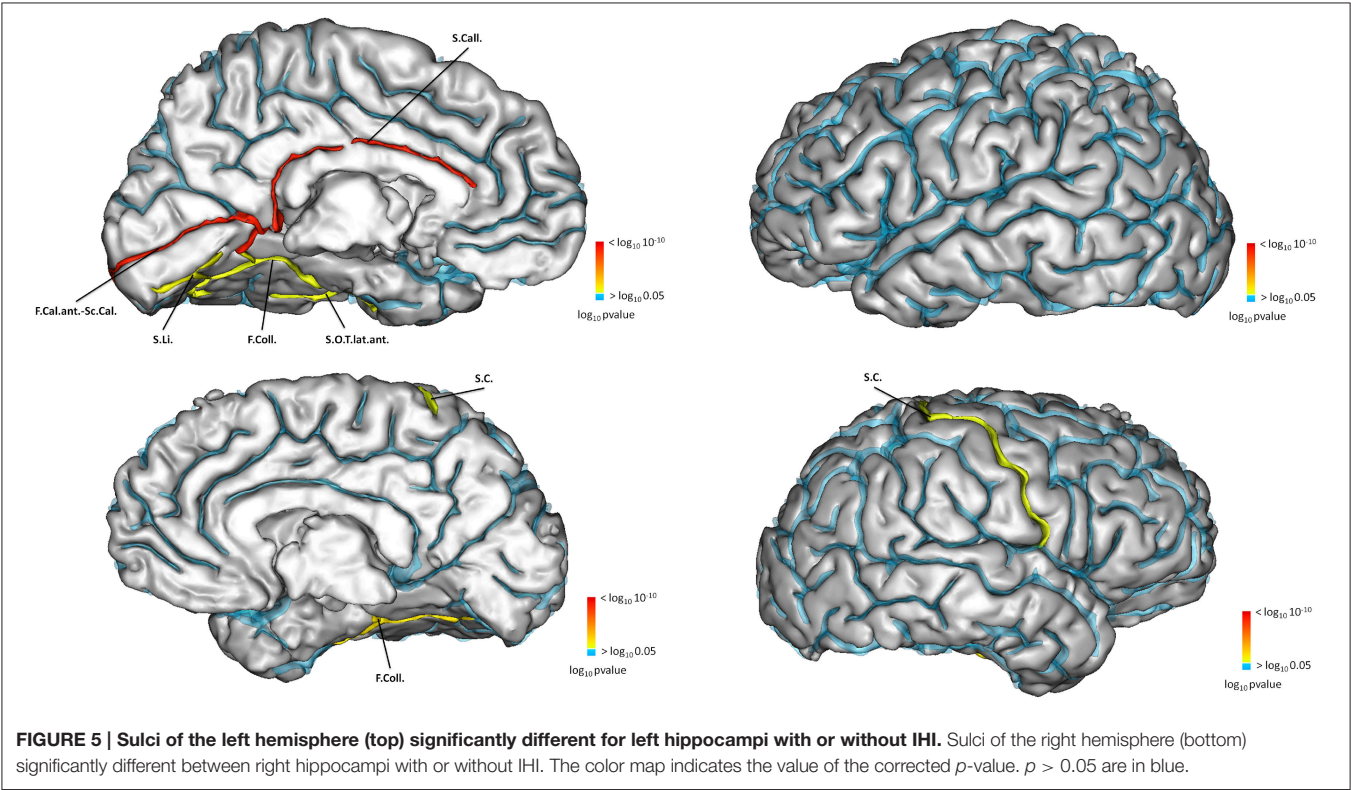

Ammonis are rudimentary structures situated in the postero-medial wall of the lateral ventricles (Humphrey, 1967). At 13 GW, the hippocampus goes from the frontal lobe to the temporal lobe on the postero-medial wall of the lateral ventricles, and surrounds a widely open hippocampal sulcus (Humphrey, 1967; Kier et al., 1997). At 16 GW the hippocampus reduces in size (relatively to the size of the brain which increases), pushed by the growth of the corpus callosum and therefore has to leave the frontal lobe to

only occupy the temporal lobe. Furthermore, this growth of the corpus callosum coincides with the growth of the callosal sulcus which appears around the 16th GW (Chi et al., 1977; Larroche, 1981; Nishikuni and Ribas, 2012). The other significant sulci found in the study appear after, during the inversion phase of the hippocampus, which occurs between the 20th GW and the 30th GW (Bajic et al., 2010). The next to appear is the calcarine fissure, around the 20th GW (Chi et al., 1977; Dorovini-Zis and Dolman, 1977; Nishikuni and Ribas, 2012). The collateral sulcus appears around the 24th GW (Chi et al., 1977; Garel et al., 2001; Nishikuni and Ribas, 2012). In our study, morphological characteristics of these sulci were altered in subjects with IHI.

Different criteria have been used in the literature to assess IHI, making it difficult to compare results across studies (Gamss et al., 2009; Raininko and Bajic, 2010). Moreover, these visual scales differ in terms of number of features to assess; those with many features being not easily applicable to larger series of over 1000 subjects. In this work, we adapted existing criteria from the literature in order to propose a new visual scale of IHI that includes the most representative published criteria of IHI (Baulac et al., 1998; Bernasconi et al., 2005), includes a reasonable number of items and leads to a robust assessment. We demonstrated that our criteria are highly reproducible across observers and rating sessions. We also defined a global criterion assessing the overall presence of an IHI. Although this criterion could theoretically be more subjective, we showed that its reproducibility is as good as for the other criteria. Furthermore, the global criterion was highly consistent with the individual scores. The detailed criteria presented above could lead to more comparable results across studies. The distribution of the sum of individual criteria indicates that there is a continuum between a normal hippocampus and IHI, with various intermediate degrees of hippocampal inversions. The sum of individual criteria can be used to assess the degree of IHI of hippocampi and for subsequent correlation with other neuroanatomical or behavioral features. It is also possible to use the global criterion in order to propose a threshold on the sum of criteria to obtain a binary classification into IHI and typical hippocampi.

Compared to the other criteria, there were much less subjects with an abnormal score for criterion C4 (about 3% of subjects), corresponding to a thicker subiculum. Interestingly, in Bernasconi et al. (2005), none of the 50 healthy subjects had an abnormally thick subiculum against 17 of the 76 patients with MCD, and 4 of the 30 patients with TLE. This criterion might thus be overrepresented in patients with MCD or TLE. Nevertheless, this hypothesis would need to be further tested in a larger population of patients with epilepsy or MCD.

IHI are highly prevalent in patients with epilepsy (30–50%), in particular in patients with MCD but also in TLE (Lehéricy et al., 1995; Baulac et al., 1998; Bernasconi et al., 2005; Bajic et al., 2009). IHI have also been described in patients with agenesis of the corpus callosum (Atlas et al., 1986), and patients with genetic anomalies (Fitoz et al., 2003; Grosso et al., 2003; Andrade et al., 2013; Boronat et al., 2015) associated with neuropsychiatric disorders including autism spectrum disorders (Campbell et al., 2006) and schizophrenia (Baker et al., 2011). IHI are thus likely to be a marker of

more extensive atypical development that may render the brain more vulnerable to pathological processes. Nevertheless, further studies are needed to fully describe IHI in different neurological and psychiatric disorders and to elucidate their putative role in pathogenesis. By providing an extensive characterization of IHI in the general population, our study shall provide a reference for future research on the role of IHI in different pathological conditions.

Our study has the following limitations. We applied a strict Bonferroni correction to the sulcal morphometry analysis. This procedure has the advantage to strictly control for false positives. Nevertheless, it may be overly conservative since sulcal measures are not statistically independent. Effect sizes were small to moderate but were within the typical range of morphometric studies of brain development, as for example these studies (Haar et al., 2014; Klein et al., 2014; Lefebvre et al., 2015) that found significant differences in brain structures volume with small to moderate effects. Furthermore, taking into account that the sulci are highly variable, we cannot expect observing bigger effects. Further studies using more comprehensive models of sulcal shapes are needed to clarify the nature of the relationships between IHI and sulcal changes.

In conclusion, IHIs are frequently found in normal subjects, predominantly in the left hemisphere. IHI are associated with extra-hippocampal morphological changes, in particular in sulci of the limbic lobe.

AUTHOR CONTRIBUTIONS

Guarantor of integrity of entire study, CC; study concepts and design or data acquisition or data analysis and interpretation, all authors; manuscript drafting or manuscript revision for important intellectual content, all authors; approval of final version of submitted manuscript, all authors; literature research, CC, FC, OC, DH; clinical studies, TB, AB, UB, CB, AC, PC, HF, JG, HG, PG, AH, BI, HL, J-LM, FN, MP, DO, TP, LP, MS, HW, RW, VF, GS; statistical analysis, CC, RT, FC, JS, CF, AM, J-FM, JAG, OC; and manuscript editing, all authors.

SOURCE OF FUNDING

This work was supported by ANR (project HM-TC, grant number ANR-09-EMER-006), by the CATI project (Fondation Plan Alzheimer), and by the program “Investissements d’avenir” (grant number ANR-10-IAIHU-06). IMAGEN was supported by the European Union-funded FP6 (LSHM-CT-2007-037286), the FP7 projects IMAGEMEND (602450) and MATRICS (603016), and the Innovative Medicine Initiative Project EU-AIMS (115300-2), Medical Research Council Program Grant “Developmental pathways into adolescent substance abuse” (93558), the NIHR Biomedical Research Centre “Mental Health” as well as the Swedish funding agency FORMAS. Further support was provided by the Bundesministerium für Bildung und Forschung eMED SysAlc: 01ZX1311E (Berlin); AERIAL: 01EE1406A (Berlin).

REFERENCES

- Andrade, D. M., Krings, T., Chow, E. W. C., Kiehl, T.-R., and Bassett, A. S. (2013). Hippocampal malrotation is associated with chromosome 22q11.2 microdeletion. *Can. J. Neurol. Sci.* 40, 652–656. doi: 10.1017/S0317167100014876
- Atlas, S. W., Zimmerman, R. A., Bilaniuk, L. T., Rorke, L., Hackney, D. B., Goldberg, H. I., et al. (1986). Corpus callosum and limbic system: neuroanatomic MR evaluation of developmental anomalies. *Radiology* 160, 355–362. doi: 10.1148/radiology.160.2.3726113
- Bajic, D., Canto Moreira, N., Wikström, J., and Raininko, R. (2012). Asymmetric development of the hippocampal region is common: a fetal MR imaging study. *AJNR Am. J. Neuroradiol.* 33, 513–518. doi: 10.3174/ajnr.A2814
- Bajic, D., Ewald, U., and Raininko, R. (2010). Hippocampal development at gestation weeks 23 to 36. An ultrasound study on preterm neonates. *Neuroradiology* 52, 489–494. doi: 10.1007/s00234-010-0673-x
- Bajic, D., Kumlien, E., Mattsson, P., Lundberg, S., Wang, C., and Raininko, R. (2009). Incomplete hippocampal inversion—is there a relation to epilepsy? *Eur. Radiol.* 19, 2544–2550. doi: 10.1007/s00330-009-1438-y
- Bajic, D., Wang, C., Kumlien, E., Mattsson, P., Lundberg, S., Eeg-Olofsson, O., et al. (2008). Incomplete inversion of the hippocampus—a common developmental anomaly. *Eur. Radiol.* 18, 138–142. doi: 10.1007/s00330-007-0735-6
- Baker, K., Chaddock, C. A., Baldeweg, T., and Skuse, D. (2011). Neuroanatomy in adolescents and young adults with 22q11 deletion syndrome: comparison to an IQ-matched group. *Neuroimage* 55, 491–499. doi: 10.1016/j.neuroimage.2010.12.041
- Baker, L. L., and Barkovich, A. J. (1992). The large temporal horn: MR analysis in developmental brain anomalies versus hydrocephalus. *Am. J. Neuroradiol.* 13, 115–122.
- Barsi, P., Kenéz, J., Solymosi, D., Kulin, A., Halász, P., Rásonyi, G., et al. (2000). Hippocampal malrotation with normal corpus callosum: a new entity? *Neuroradiology* 42, 339–345. doi: 10.1007/s002340050895
- Baulac, M., De Grissac, N., Hasboun, D., Oppenheim, C., Adam, C., Arzimanoglou, A., et al. (1998). Hippocampal developmental changes in patients with partial epilepsy: magnetic resonance imaging and clinical aspects. *Ann. Neurol.* 44, 223–233. doi: 10.1002/ana.410440213
- Bernasconi, N., Kinay, D., Andermann, F., Antel, S., and Bernasconi, A. (2005). Analysis of shape and positioning of the hippocampal formation: an MRI study in patients with partial epilepsy and healthy controls. *Brain* 128, 2442–2452. doi: 10.1093/brain/awh599
- Bohbot, V. D., Kalina, M., Stepankova, K., Spackova, N., Petrides, M., and Nadel, L. (1998). Spatial memory deficits in patients with lesions to the right hippocampus and to the right parahippocampal cortex. *Neuropsychologia* 36, 1217–1238. doi: 10.1016/S0028-3932(97)00161-9
- Boronat, S., Mehan, W. A., Shaaya, E. A., Thibert, R. L., and Caruso, P. (2015). Hippocampal abnormalities in Magnetic Resonance Imaging (MRI) of 15q duplication syndromes. *J. Child Neurol.* 30, 333–338. doi: 10.1177/0883073814538669
- Bronen, R. A., and Cheung, G. (1991). MRI of the normal hippocampus. *Magn. Reson. Imaging* 9, 497–500. doi: 10.1016/0730-725X(91)90035-K
- Burgess, N. (2002). The hippocampus, space, and viewpoints in episodic memory. *Q. J. Exp. Psychol.* 55, 1057–1080. doi: 10.1080/02724980244000224
- Campbell, L. E., Daly, E., Toal, F., Stevens, A., Azuma, R., Catani, M., Ng, V., et al. (2006). Brain and behaviour in children with 22q11.2 deletion syndrome: a volumetric and voxel-based morphometry mri study. *Brain* 129(Pt 5), 1218–1228. doi: 10.1093/brain/awl066
- Chi, J. G., Dooling, E. C., and Gilles, F. H. (1977). Gyral development of the human brain. *Ann. Neurol.* 1, 86–93. doi: 10.1002/ana.410010109
- Dorovini-Zis, K., and Dolman, C. L. (1977). Gestational development of brain. *Arch. Pathol. Lab. Med.* 101, 192–195.
- Duvernoy, H. (2005). *The Human Hippocampus: Functional Anatomy, Vascularization and Serial Sections with MRI*. Berlin: Springer Verlag.
- Fischer, C., Operto, G., Laguitton, S., Perrot, M., Denghien, I., Rivière, D., et al. (2012). Morphologist 2012: the new morphological pipeline of BrainVISA. *Hum. Brain Mapp.*
- Fitoz, S., Atasoy, C., Deda, G., Erden, I., and Akyar, S. (2003). Hippocampal malrotation with normal corpus callosum in a child with opitz syndrome. *Clin. Imaging* 27, 75–76. doi: 10.1016/S0899-7071(02)00505-3
- Gamss, R. P., Slasky, S. E., Bello, J. A., Miller, T. S., and Shinnar, S. (2009). Prevalence of hippocampal malrotation in a population without seizures. *AJNR Am. J. Neuroradiol.* 30, 1571–1573. doi: 10.3174/ajnr.A1657
- Garel, C., Chantrel, E., Brisse, H., Elmaleh, M., Luton, D., Oury, J.-F., et al. (2001). Fetal cerebral cortex: normal gestational landmarks identified using prenatal MR imaging. *Am. J. Neuroradiol.* 22, 184–189.
- Grosso, S., Farnetani, M., A., Berardi, R., Bartolini, G., Carpentieri, M., Galluzzi, P., et al. (2003). Medial temporal lobe dysgenesis in muenke syndrome and hypochondroplasia. *Am. J. Med. Genet. A* 120A, 88–91. doi: 10.1002/ajmg.a.10171
- Haar, S., Berman, S., Behrmann, M., and Dinstein, I. (2014). Anatomical abnormalities in autism? *Cereb. Cortex* 2014:bhu242. doi: 10.1093/cercor/bhu242. [Epub ahead of print].
- Humphrey, T. (1967). The development of the human hippocampal fissure. *J. Anat.* 101, 655–676.
- Jenkinson, M., Bannister, P., Brady, M., and Smith, S. (2002). Improved optimization for the robust and accurate linear registration and motion correction of brain images. *Neuroimage* 17, 825–841. doi: 10.1006/nimg.2002.1132
- Jenkinson, M., and Smith, S. (2001). A global optimisation method for robust affine registration of brain images. *Med. Image Anal.* 5, 143–156. doi: 10.1016/S1361-8415(01)00036-6
- Kier, E. L., Kim, J. H., Fulbright, R. K., and Bronen, R. A. (1997). Embryology of the human fetal hippocampus: MR imaging, anatomy, and histology. *Am. J. Neuroradiol.* 18, 525–532.
- Kim, H., Chupin, M., Colliot, O., Bernhardt, B. C., Bernasconi, N., and Bernasconi, A. (2012a). Automatic hippocampal segmentation in temporal lobe epilepsy: impact of developmental abnormalities. *Neuroimage* 59, 3178–3186. doi: 10.1016/j.neuroimage.2011.11.040
- Kim, H., Mansi, T., Bernasconi, N., and Bernasconi, A. (2012b). Surface-based multi-template automated hippocampal segmentation: application to temporal lobe epilepsy. *Med. Image Anal.* 16, 1445–1455. doi: 10.1016/j.media.2012.04.008
- Klein, D., Rotarska-Jagiela, A., Genc, E., Sritharan, S., Mohr, H., Roux, F., et al. (2014). Adolescent brain maturation and cortical folding: evidence for reductions in gyrification. *PLoS ONE* 9:e84914. doi: 10.1371/journal.pone.0084914
- Larroche, J. C. (1981). Morphological criteria of central nervous system development in the human foetus. *J. Neuroradiol.* 8, 93–108.
- Lefebvre, A., Beggiani, A., Bourgeron, T., and Toro, R. (2015). Neuroanatomical diversity of Corpus callosum and brain volume in autism: meta-analysis, analysis of the autism brain imaging data exchange project, and simulation. *Biol. Psychiatry* 78, 126–134. doi: 10.1016/j.biopsych.2015.02.010
- Lehéricy, S., Dormont, D., Sémah, F., Clémenceau, S., Granat, O., Marsault, C., et al. (1995). Developmental abnormalities of the medial temporal lobe in patients with temporal lobe epilepsy. *AJNR Am. J. Neuroradiol.* 16, 617–626.
- Lucarelli, R. T., Peshock, R. M., McColl, R., Hulsey, K., Ayers, C., Whittemore, A. R., et al. (2013). MR imaging of hippocampal asymmetry at 3T in a multiethnic, population-based sample: results from the Dallas Heart Study. *AJNR Am. J. Neuroradiol.* 34, 752–757. doi: 10.3174/ajnr.A3308
- Maguire, E. A. (2001). Neuroimaging, memory and the human hippocampus. *Rev. Neurol. (Paris)* 157, 791–794. doi: 10.1016/S0896-6273(02)00830-9
- Moskal, J. R., Kroes, R. A., Otto, N. J., Rahimi, O., and Claiborne, B. J. (2006). Distinct patterns of gene expression in the left and right hippocampal formation of developing rats. *Hippocampus* 16, 629–634. doi: 10.1002/hipo.20198
- Nishikuni, K., and Ribas, G. C. (2012). Study of fetal and postnatal morphological development of the brain sulci. *J. Neurosurg. Pediatr.* 11, 1–11. doi: 10.3171/2012.9.PEDS12122
- Pedraza, O., Bowers, D., and Gilmore, R. (2004). Asymmetry of the hippocampus and amygdala in MRI volumetric measurements of normal adults. *J. Int. Neuropsychol. Soc.* 10, 664–678. doi: 10.1017/s1355617704105080
- Peltier, B., Hurtevent, P., Trehan, G., Derambure, P., Pruvo, J.-P., and Soto-Ares, G. (2005). IRM des malformations de l'hippocampe dans l'épilepsie temporale réfractaire. *Neuroradiologie* 86, 69–75. doi: 10.1016/s0221-0363(05)81324-1
- Raininko, R., and Bajic, D. (2010). Hippocampal malrotation: no real malrotation and not rare. *Am. J. Neuroradiol.* 31:E39. doi: 10.3174/ajnr.A2013

- Righini, A., Zirpoli, S., Parazzini, C., Bianchini, E., Scifo, P., Sala, C., et al. (2006). Hippocampal infolding angle changes during brain development assessed by prenatal MR imaging. *Am. J. Neuroradiol.* 27, 2093–2097.
- Schumann, G., Loth, E., Banaschewski, T., Barbot, A., Barker, G., Büchel, C., et al. (2010). The IMAGEN study: reinforcement-related behaviour in normal brain function and psychopathology. *Mol. Psychiatry* 15, 1128–1139. doi: 10.1038/mp.2010.4
- Stiers, P., Fonteyne, A., Wouters, H., D'Agostino, E., Sunaert, S., and Lagae, L. (2010). Hippocampal malrotation in pediatric patients with epilepsy associated with complex prefrontal dysfunction. *Epilepsia* 51, 546–555. doi: 10.1111/j.1528-1167.2009.02419.x
- Sun, T., Patoine, C., Abu-Khalil, A., Visvader, J., Sum, E., Cherry, T., et al. (2005). Early asymmetry of gene transcription in embryonic human left and right cerebral cortex. *Science* 308, 1794–1798. doi: 10.1126/science.11110324
- Viera, A. J., and Garrett, J. M. (2005). Understanding interobserver agreement: the Kappa statistic. *Fam. Med.* 37, 360–363.
- Disclaimer:** The sponsors of the study had no role in study design, data analysis or interpretation, writing or decision to submit the report for publication.
- Conflict of Interest Statement:** The authors declare that the research was conducted in the absence of any commercial or financial relationships that could be construed as a potential conflict of interest.

Copyright © 2015 Cury, Toro, Cohen, Fischer, Mhaya, Samper-González, Hasboun, Mangin, Banaschewski, Bokde, Bromberg, Buechel, Cattrell, Conrod, Flor, Gallinat, Garavan, Gowland, Heinz, Ittermann, Lemaitre, Martinot, Nees, Paillère Martinot, Orfanos, Paus, Poustka, Smolka, Walter, Whelan, Frouin, Schumann, Glaunès, Colliot and The IMAGEN Consortium. This is an open-access article distributed under the terms of the Creative Commons Attribution License (CC BY). The use, distribution or reproduction in other forums is permitted, provided the original author(s) or licensor are credited and that the original publication in this journal is cited, in accordance with accepted academic practice. No use, distribution or reproduction is permitted which does not comply with these terms.